Annual Research & Review in Biology



Volume 39, Issue 5, Page 65-77, 2024; Article no.ARRB.116512 ISSN: 2347-565X, NLM ID: 101632869 (Past name: Annual Review & Research in Biology, Past ISSN: 2231-4776)

Toxicity of Two Therapeutants Hydrogen Peroxide and Formalin in Nile Tilapia (*Oreochromis niloticus*)

Avanish Dixit^a, Gijo Ittoop^{a*}, Devika Pillai^a, Rehna A^a, Leena Chandrasekhar^b and Suresh N Nair^b

^a Kerala University of Fisheries and Ocean Studies, Kochi Kerala, India. ^b Kerala Veterinary and Animal Sciences University Mannuthy, Thrissur Kerala, India.

Authors' contributions

This work was carried out in collaboration among all authors. 'Author A' designed the study, performed the statistical analysis, wrote the protocol, and wrote the first draft of the manuscript. 'Author B' and 'Author C' managed the analyses of the study. 'Author C' managed the literature searches. All authors read and approved the final manuscript.

Article Information

DOI: https://doi.org/10.9734/arrb/2024/v39i52082

Open Peer Review History:

This journal follows the Advanced Open Peer Review policy. Identity of the Reviewers, Editor(s) and additional Reviewers, peer review comments, different versions of the manuscript, comments of the editors, etc are available here: https://www.sdiarticle5.com/review-history/116512

Original Research Article

Received: 04/03/2024 Accepted: 07/05/2024 Published: 14/05/2024

ABSTRACT

The FDA has granted approval for the use of chemicals hydrogen peroxide and formalin in aquaculture. The toxicity of these two compounds was evaluated in the current study for freshwater Nile tilapia (Oreochromis niloticus) weighing 75 ± 2.5 g. For 96 hours, ten fish each were subjected in triplicate to concentrations of hydrogen peroxide at 0 ppm, 150 ppm, 250 ppm, 350 ppm, 450 ppm, and 600 ppm. Similarly, for 96 hours, 10 fish each were subjected in triplicate to the following concentrations of formalin: 0 ppm, 50 ppm, 100 ppm, 150 ppm, 200 ppm, 250 ppm, 300 ppm, 350 ppm, 400 ppm, and 450 ppm. Every day, the mortality rate was noted. Each chemical's LD50 was determined using the non-linear regression approach. Hematological parameters, such as white

^{*}Corresponding author: E-mail: gijoittoop@gmail.com;

Cite as: Dixit, A., Ittoop, G., Pillai, D., A, R., Chandrasekhar, L., & Nair, S. N. (2024). Toxicity of Two Therapeutants Hydrogen Peroxide and Formalin in Nile Tilapia (Oreochromis niloticus). Annual Research & Review in Biology, 39(5), 65–77. https://doi.org/10.9734/arrb/2024/v39i52082

blood cells, red blood cell, hemoglobin, and thrombocyte number as well as serum parameters, such as ALT, AST, creatinine, and BUN, and enzymes that inhibit free radicals, such as SOD, CAT, and GSH, were determined following the collection of blood and liver tissue. Following the slaughter fish. The liver, muscle, gills, and heart were collected for histopathology. The LC50 values for formalin and hydrogen peroxide were found to be 231.2 µg/ml and 314.6 µg/ml, respectively. Sublethal concentrations of hydrogen peroxide significantly increased hematological parameters such as total WBC, RBC, hemoglobin, and thrombocyte count, and serum parameters such as ALT, AST, creatinine, and BUN, while antioxidant enzymes such as SOD, CAT, and GSH significantly decreased. Fish exposed to formalin had significantly higher levels of ALT, AST, creatinine, BUN, and significantly lower levels of antioxidant enzymes. Histology of the muscles of fish that were exposed to sublethal concentrations of two chemicals showed hyperplasia, lamellar fusion of the gills, infiltration of hemocytes and muscular atypia in the heart, and separation of muscle fiber bundles in the liver.

Keywords: Therapeutant; Nile tilapia; hydrogen peroxide; formalin.

1. INTRODUCTION

Aquaculture is defined as "the organized cultivation of aquatic creatures, such as finfish, crustaceans, molluscs, and aquatic plants, in freshwater, seawater, brackish water, and inland saline water" (13). As of 2020, the industry is regarded as one of the world's fastest-growing food production systems, accounting for around 52% of worldwide fish and invertebrate production and 97% of total seaweed production. Globally, aquaculture has expanded and intensified at an incredible rate, much exceeding the annual growth rate of terrestrial livestock and dairy production, which reached an all-time high in 2018 [14,26].

Infectious diseases present a major constraint on aquaculture production, causing high mortality growth levels and impaired due to infection. Antimicrobials (natural or synthetic origin) that are sufficiently non-toxic to the host are generally used as chemotherapeutic agents for the treatment of infectious diseases and as prophylactic agents in aquaculture [6,22]. Additionally, antibiotics are utilized in aquaculture as preventative or therapeutic interventions [40]. Since antibiotics can be highly costly and accumulate in the tissues of aquatic animals. their use in aquaculture creates public health issues due to the spread of antimicrobial resistance [5,12,13,27].

In order to control the external infections of farmed fish, FDA has approved only one therapeutic chemical (Formalin) and three Low Regulatory Priority substances (sodium chloride, hydrogen peroxide, and acetic acid) [29,33,34,41]. External bacteria and parasites may be successfully controlled by hydrogen peroxide [39,1,24,2,7]. Hydrogen peroxide has been considered as a 'green' therapeutants which do not contribute residues to the [23]. environment Formaldehyde hydrate (Formalin), which has an electrophilic nature, may react with the functional groups of many biological macromolecules, including proteins, DNA and RNA, polysaccharides, and glycoproteins [20,8,9,21]. Formalin is one of the most applied chemical therapeutant in intensive aquaculture [15,8,41]. It may be used as a prophylactic measure or with therapeutic purposes and is extremely effective against most parasites (Ichthyophthirius protozoan spp., Costia spp., Epistylis spp., Chilodonella spp., Scyphidia sp., Trichodina spp.) and monogenetic trematodes (Cleidodiscus spp., Gyrodactylus spp. and Dactylogyrus spp. FDA 1996 [15,32,41].

2. MATERIALS AND METHODS

2.1 Experimental Animals

In total, 480 disease-free, healthy fish (O. niloticus of size 84.51 ± 22.59 gm) were used in the experimental investigation. These fish were obtained from Perumbavoor, Ernakulam, Kerala, during the second week of August 2022. According to the requirements set forth by CPCSEA for Experimentation on Fishes, 2021, entire study was conducted in the an with sufficient environment management. operation, care, and maintenance facilities (No. 1174/ac/08/CPCSEA). The experiment was carried out in the wet lab of the Kerala University of Fisheries and Ocean Studies (KUFOS), Panangad, Kochi, Faculty of Fisheries Science, Department Aquatic Animal of Health Management.

2.2 Determination of 96hr LD₅₀

LC₅₀ of H₂O₂ and formalin for 96 hr were determined as per test no. 203 of OECD guidelines with some modifications (OECD, 2019). Ten fish were kept in 100 L water in triplicate for treatments and control. The concentrations of H₂O₂ used were 0 ppm, 150 ppm, 250 ppm, 350 ppm, 450 ppm and 600 ppm. The guarantined and acclimatized fish were kept in respective tanks for 48 hours before starting the experiment. After adding respective dose of H₂O₂, water quality parameters were recorded. The water quality parameters were maintained optimum by continuous aeration and 50% water exchange. The respective dose of H₂O₂ was added daily. H₂O₂ was provided by Merck life science private limited. Mumbai. No feeding was done. Mortality in each tank was recorded daily.

In the case of formalin, the concentrations used were 0 ppm, 50 ppm, 100 ppm, 150 ppm, 200 ppm, 250 ppm, 300 ppm, 350 ppm, 400 ppm and 450 ppm. Feeding was not done. The water quality parameters were maintained optimum by continuous aeration and 50% water was exchanged and added appropriate dose daily. Formalin was provided by Emplura Merck life science private limited, Mumbai. Mortality in each tank was recorded daily.

2.3 Blood Sampling

After 96 hours of experiment, fishes that survived were anaesthetized by using clove oil (Eugenol) 0.5 mL/L. Blood samples were collected using sterile syringes (2.5 ml, 24 gauge) from caudal vein. The blood sample were collected with the addition of anticoagulant EDTA (Himedia) (1 g EDTA in 10 ml of distilled water, pH 8), in plastic K3 EDTA tubes (Microsidd. India) for haematological analysis and without anticoagulant in 1.5 ml Eppendorf tubes for serum analysis.

2.4 Haematological Parameters

The haematological parameter like WBC (white blood corpuscles count), RBC (red blood corpuscles count), HGB (Haemoglobin), PLT (thrombocytes count) were analysed, using haematology analyser (Benesphera, India).

2.5 Serum Analysis

The blood sample for serum analysis were allowed to coagulate at room temperature.

Subsequently, the samples were centrifuged for 20 min at 3000 rpm. Blood serum was collected and stored at -20°C and used for further analysis. Blood serum concentration of alanine transaminase (ALT), aspartate transaminase (AST), creatinine (CRE) and, blood urea nitrogen (BUN) was measured using Serum Analyzer (Fuji, Japan) making use of the respective slides supplied for use in the equipment.

2.6 Antioxidant Enzyme Assay

Antioxidant enzyme activity such as superoxidase dismutase, SOD (Madesh and Balasubramanian, (1998)), catalase CAT (Sinha, 1972), Reduced glutathione (GSH) (Sedlak and Lindsay, 1968) in liver of Nile tilapia were analysed.

2.7 Histology

The muscle, liver, gill and heart tissue of Nile tilapia exposed to different concentrations of H_2O_2 and formalin were aseptically and carefully removed and fixed in 10% Neutral Formalin Buffer (NBF). The tissues were processed, sections were made and haematoxylin - eosin staining was done (Roberts,2012). The slides were observed under trinocular microscope (ZEISS, Carl Zeiss India) with camera attached (Leica, Germany) using 100X and 200X magnifications.

2.8 Statistical Analysis

All the data are expressed as mean \pm standard deviation (Mean \pm SD). The data were compared using a one-way analysis of variance (ANOVA). The significance level was set at P < 0.05. Statistical analysis was performed with the software package SPSS 26. Post hoc tests for comparison of means were also done using the same software.

3. RESULTS

3.1 Water Quality Parameters in the Acute Toxicity Test with H₂O₂

Water quality parameters were tested after the addition of respective doses of H_2O_2 in the treatment tanks. The range of water quality parameters in were optimum and are presented in Table 1.

Water Quality Parameter	Control	Treatment
pH	7-7.5	7-8
Alkalinity	122-128 ppm of CaCO ₃	122-130 ppm of CaCO ₃
Hardness	160-178 ppm of CaCO ₃	157-178 ppm of CaCO ₃
Dissolved oxygen	6-9 ppm	22-28.2 ppm
Temperature	25-29°c	25-29°c
Ammonia	0.01-0.05	0.01-0.05

Table 1.Water quality parameters in the acute toxicity test with H₂O₂

3.2 Determination of 96hr LC_{50} of H_2O_2 in Nile Tilapia

The mean mortality rate obtained for 96 hr acute toxicity tests at various concentrations of H_2O_2 are given in Table 2. The results when analysed by non-linear regression model, the log logEC₅₀ was found to be 2.498 and LC₅₀ was found to be 314.6 ppm of H_2O_2 (Fig. 1).

3.3 Haematological, Serological and Antioxidant Enzyme Activity Analysis of Nile Tilapia Exposed to H₂O₂

The haematological parameters such as RBC, WBC, HGB and PLT of fish from control and treatment groups are presented in Table 3. The results obtained in the present study revealed that there is significant ($P \le 0.05$) difference in haematological parameters due to lethal (≥ 250 ppm) and sublethal dosage of H₂O₂ (≤ 150 ppm). It can be observed that all the parameters increased at a dosage of 150 ppm and as the concentration of H₂O₂ increased, there is considerable reduction in all the parameters measured.

Table	2. The mortality rates of Nile tilapia
treated	with different concentrations of H ₂ O ₂

Concentration	Mean Mortality Rate		
0 ppm	0%		
150 ppm	6.7%		
250 ppm	26.7%		
350 ppm	60%		
450 ppm	83%		
600 ppm	100%		

The serum parameters of *O. niloticus* when exposed to different concentrations of H_2O_2 are given in Table 3. All the parameters significantly increased at a concentration of 250 ppm and beyond, compared to control. The ALT, AST, CRE and BUN of fish from control and treatment groups were presented in Table 3. The results obtained in the present study revealed that there is significant (P≤ 0.05) difference in serological parameters due to lethal and sublethal dosage of H_2O_2 . It can be observed that up to 150 ppm of H_2O_2 there was no significant increase in these parameters, but at 250 ppm and above, all the parameters significantly increased.

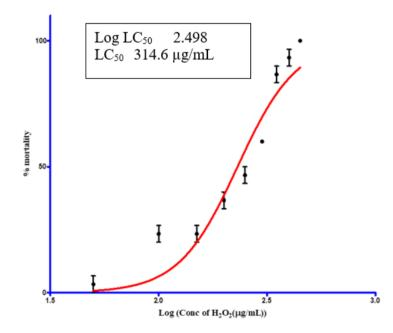

Fig. 1. LC₅₀ of H₂O₂ in Nile tilapia

Activity of antioxidant enzymes such as SOD, CAT and GSH in liver of Nile tilapia exposed to different concentrations of H₂O₂ were measured. All The values are given in Fig. 2. SOD and GSH are given in primary axis and CAT values ware given in secondary axis. GSH reduced significantly at 150 ppm and below. Catalase level at 150 ppm was similar to that of control, increased significantly but above that concentration. The SOD activity significantly reduced at 450 ppm of H₂O₂.

3.4 Water Quality Parameters in the Acute Toxicity test of Formalin in Nile Tilapia

The results of the physiochemical characteristics of the rearing water from treatment tanks with different concentrations of formalin are presented in Table 4. Although addition of formalin results in reduction of oxygen content and hardness, all the values were within optimum range.

Table 3. Haematologica	al and serologica	I parameters of Nile	tilapia exposed H ₂ O ₂
------------------------	-------------------	----------------------	---

Parameters	Control	150 ppm	250 ppm	350 ppm	450 ppm	F value	Sig. value
RBC (×10 ⁶ /µl)	1.65±0.28 ^a	1.87±0.23 ^b	1.26±0.27 ^c	1.33±0.13 ^c	1.23±0.11°	4.858	0.019
WBC(×10³/µl)	164.3±10.42 ^a	173.33±5.13 ^a	165.5±8.08 ^a	131.9±9.05 ^b	120.7±12.2 ^b	18.813	< 0.001
HGB (g/dl)	8.56±1.15+ ^a	10.76±1.24 ^a	7.23±0.64 ^b	7.36±0.75 ^b	7.53±0.80 ^b	18.813	0.005
PLT(×10³/µl)	58.66±4.04 ^a	64±5.46 ^a	62.66±5.8 ^a	43.33±3.05 ^b	39.66±2.51 ^b	19.863	< 0.001
AST (u/l)	157±13.45 ^a	141±19.6 ^a	224±23.64 ^b	246.3±22.0 ^b	250.3±24.3 ^b	17.637	< 0.001
ALT (u/l)	8±1.73 ^a	9.2±2.1ª	11.66±0.57 ^b	24±1.58 ^b	26.3±1.73 ^b	37.754	< 0.001
CRE (mg/dl)	0.16±0.03 ^a	0.16±0.04 ^a	0.23±0.03 ^b	0.26±0.01 ^b	0.34±0.03 ^b	16.179	< 0.001
BUN (mg/dl)	1.01±0.02 ^a	1.03±0.15 ^a	1.66±0.05 ^b	1.72±0.04 ^b	1.68±0.2 ^b	29.322	< 0.001
	Antioxidant enzymes activity U/mg protein 0 1 2 2 9 2 8 6 0 0 0 0	ppm 150 p	pm 250 ppr	n 350 ppm		5.5 5 4.5 4 3.5 3 2.5 2 1.5 1 0.5 0	

■SOD ■GSH ■CAT

Fig. 2. Activity of antioxidant enzymes of Nile tilapia exposed H₂O₂

Water Quality Parameter	Control	Treatment	
рН	7-7.5	7-8	
Alkalinity	122-128 ppm of CaCO₃	100-128 ppm of CaCO ₃	
Hardness	178 ppm of CaCO ₃	115-140 ppm of CaCO ₃	
Dissolved oxygen	6-9 ppm	5.2 – 5.6 ppm	
Temperature	25-29 °c	25-29 °c	
Ammonia	0.01-0.05	0.01-0.05	

Table 5. The mortality rate of Nile tilapia is treated with different concentrations of formalin

Concentration of formalin	Mean of Mortality Rate		
0 ppm	0%		
50 ppm	6%		
100 ppm	23%		
150 ppm	23%		
200 ppm	36%		
250 ppm	46%		
300 ppm	60%		
350 ppm	86%		
400 ppm	93%		
450 ppm	100%		

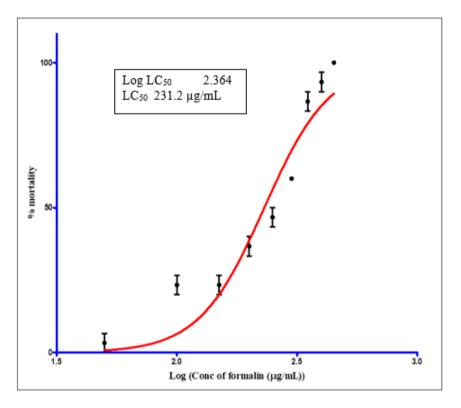

Fig. 3. LC₅₀ of formalin in Nile tilapia

3.5 Determination of LC₅₀ of Formalin in Nile Tilapia

The mean mortality rate obtained for acute toxicity tests at various concentrations of formalin are given in Table 5. The results when analysed by non-linear regression model, the log LC_{50} was found to be 2.364 and LC_{50} value of formalin in Nile tilapia was found to be 231.2 ppm (Fig. 3).

3.6 Haematological, Serological and Antioxidant Enzyme Activity of Nile Tilapia Exposed to Formalin

The haematological and serum parameters of *O. niloticus* when exposed to different

concentrations such as 0 ppm, 50 ppm, 150 ppm and 250 ppm of formalin were given in Table 6. All the parameters increased at 150 ppm and then significantly reduced (P<0.05) at 250 ppm. The serum parameters as AST, ALT, creatinine, and BUN showed significant difference between the treatments. All the parameters were significantly increased at concentrations \geq 150 ppm of formalin.

Activity of antioxidant enzymes such as SOD, CAT, and GSH were given in Fig. 4. SOD and GSH are given in primary axis and CAT values were given in secondary axis. SOD, CAT and GSH significantly reduced with increasing concentration of formalin.

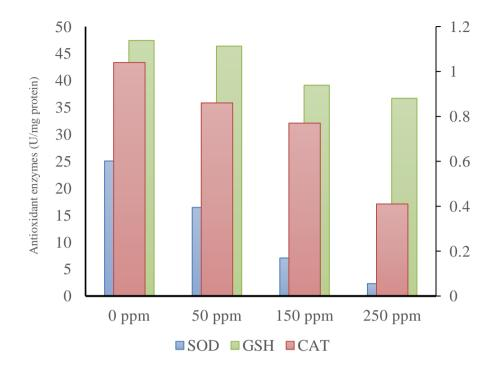

Fig. 4. Antioxidant enzyme activity in Nile tilapia exposed to formalin

Table 6. Hematological and Serological parameters of Nile tilapia exposed to formalin

Parameters	0 ppm	50 ppm	150 ppm	250 ppm	F value	Sig. value
RBC(×10 ⁶ /µl)	1.36±0.10 ^a	1.38±0.10 ^a	1.63±052 ^b	1.24±0.22 ^c	0.922	0.003
WBC(x10 ³ /µl)	140.4±2.9 ^a	156.1±10.8 ^b	202.36±2.3°	133.13±14.5 ^d	33.692	< 0.001
HGB (g/dl)	8.4±0.65 ^a	8.5±0.26 ^a	9.3±0.5 ^a	7.7±0.5 ^b	5.584	0.023
PLT (×10 ³ /µl)	29.66±3.2 ^a	36.66±2.08 ^a	63.33±5.7 ^b	43.66±3.2°	43.291	< 0.001
AST (u/l)	128.6±16.9 ^a	138.33±8.5 ^a	159.33±17.38 ^b	178.6±32.57°	3.470	< 0.001
ALT (u/l)	10.66±1.15 ^a	12.66±2.08 ^{ab}	15.66±3 ^b	21.66±1.52 ^d	16.220	< 0.001
CRE (mg/l)	1.83±0.23 ^a	1.8±0.3ª	2.9±0.2 ^b	3.16±0.35 ^b	19.779	< 0.001
BUN (mg/l)	0.256±0.03 ^a	0.33±0.02 ^a	0.563±0.06 ^b	0.583±0.03 ^b	48.531	< 0.001

3.7 Histopathology of Nile Tilapia Treated with H₂O₂ and Formalin

The results obtained after haematoxylin and eosin staining of muscle tissue sections at different concentrations of H₂O₂ and formalin were given in Fig. 5. Fig. 5A and 5B represented the muscle tissues of control showing normal structure. At concentration of 150 ppm of H_2O_2 , presented marked reduction а in the interfascicular space between the muscle bundles and a few focal areas of necrosis (Fig. 5C). At the lethal concentration of 350 ppm (Fig. 5D), muscle fibres were completely disorganized with increased endomycial distance and vacuolations. At 50 ppm formalin (Fig. 5E), marked reduction in the interfascicular space with infiltration of blood cells was observed. At 250 ppm formalin (Fig. 5F), the muscle fibre bundles were completely disorganized and had loss of architecture and vacuolation.

The H&E-stained liver sections were given in Fig. 6. The control sections revealed the presence of melanomacrophage centres associated with liver tissue and pancreatic tubules were seen distributed in hepatic tissue (Fig. 6A&B). In the liver tissue exposed to 350 ppm of H_2O_2 , (Fig. 6C), the melanomacrophage centres were almost absent and the hepatocytes were vacuolated, necrotic with karyorrhexis and pyknosis. Hyperplasia of hepatocytes was also evident. The section of liver of the fish exposed to lethal concentration of formalin (250 ppm) (Fig. 6D) showed that the cells were disoriented, hyperplasic, vacuolated, further the margins of

hepatocytes were not distinct and there were necrotic areas with syncytial cells.

The histological section of the gills of the healthy fish (Fig. 7A) showed well-formed secondary lamellae with erythrocytes in the centre. The filament cartilage of the primary lamellae was also well formed (Fig. 7B). In the case of fish exposed to 350 ppm of H_2O_2 (Fig. 7C), the secondary lamellae were shrunken with very few blood cells. There was sloughing of secondary lamellae from the tip of the filament. The filament cartilage was degenerated. The gills of fish exposed to 250 ppm of formalin (Fig. 7D) showed extensive infiltration of blood cells and degenerated filament cartilage.

In the control fish, the heart muscle fibres were found highly organized having blood cells (Fig. 8A&B). But in the heart tissue of the fish exposed to 150 ppm H_2O_2 , the muscle fibres were shrunk (Fig. 8C). At 350 ppm, the heart muscle cells were highly disorganized and there was heavy infiltration of blood cells into the interstitial spaces. Haemorrhage and congestion were noted. In the case of fish exposed to 250 ppm formalin, there was vacuolation, infiltration of blood cells and pericarditis (Fig. 8D).

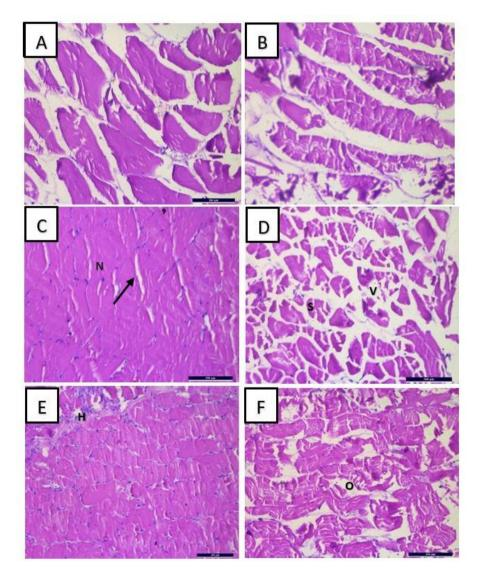

Fig. 5. Muscle tissue section of Nile tilapia exposed to different concentrations of H₂O₂ and formalin after exposure for 96 hrs (200X)

A & B: Control; C: At 150 ppm of H₂O₂ showing necrosis (N) and decreased space between muscle fibres (arrow); D: At 350 ppm of H₂O₂ splitting of muscle fibres (S) and vacuolation (V); E: At 50 ppm formalin showing infiltration of haemocytes (H); F: At 250 ppm of formalin showing disoriented muscle fibres (O)

Dixit et al.; Ann. Res. Rev. Biol., vol. 39, no. 5, pp. 65-77, 2024; Article no.ARRB.116512

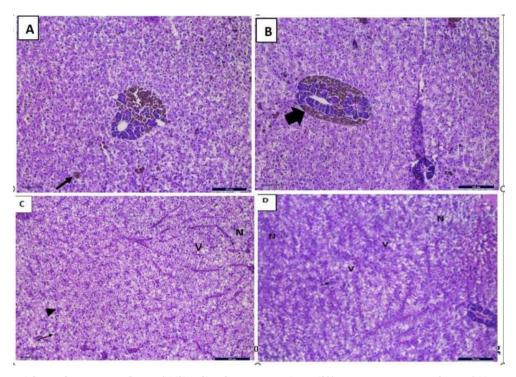

Fig. 6. Liver tissue section of Nile tilapia exposed to different concentration of H_2O_2 and formalin after exposure for 96 hrs (200X)

A & B: Control with melanomacrophage centers (MMC) (thin arrow) and pancreatic tubules (thick arrow). C: At 350 ppm H₂O₂, there is absence of MMC, hepatocytes vacuolated (V), areas of necrosis (N), karyorrhexis (arrowhead) and pyknosis (arrow). D: At 250 ppm of formalin, the hepatocytes are disorganized, cell membrane indistinct, syncytial cells (arrow), vacuole formation (V) and necrosis (N)

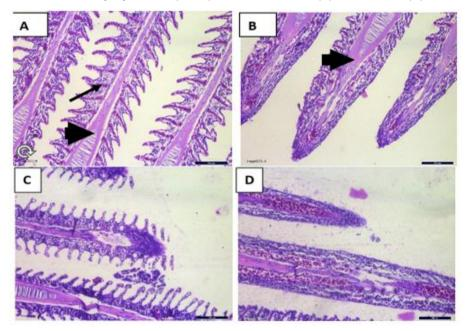

Fig. 7. Gill tissue section of Nile tilapia exposed to different concentration of H₂O₂ and formalin after exposure for 96 hrs (200X)

A. Gill section of control fish with secondary lamellae with erythrocytes in the centre (thin arrow), B. Well-formed filament cartilage (arrow head). C. Gills of fish exposed to 350 ppm of H₂O₂ showing shrinking of secondary lamellae and lack of erythrocytes, sloughing of lamellae, degenerative changes in the filament cartilage. D. Gill lamellae of Nile tilapia exposed to 250 ppm formalin showing massive infiltration of erythrocytes and degenerated filament cartilage

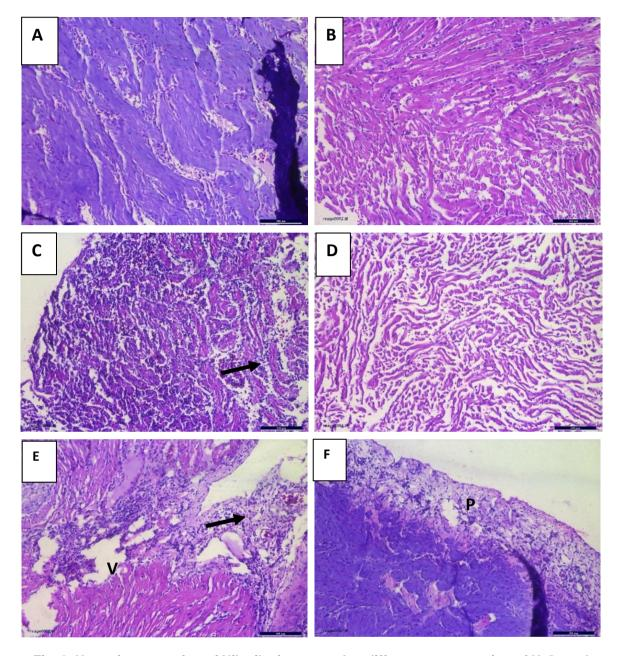

Fig. 8. Heart tissue section of Nile tilapia exposed to different concentration of H₂O₂ and formalin after exposure for 96 hrs (200X)

A. Bulbus arteriosus; B. Atrium; C. Heart tissue of Nile tilapia exposed to 350 ppm H₂O₂ with disorganised muscle fibers (arrow); D. Shrinking of muscle fibers exposed to 150 ppm H₂O₂; E. Heart tissue of Nile Tilapia exposed to 250 ppm formalin showing vacoulation (V) and pericarditis (arrow); F. thickening of pericardium/Pericarditis (P)

4. DISCUSSION

Acute toxicity of H_2O_2 to several fish species has been determined in various studies and the LC₅₀ it was found to vary between 50 to 2010 mg/L [11,1,28]. Hydrogen peroxide can be toxic to fish, resulting in morbidity due to gill damage or mortality depending on the size of the fish, fish species, water temperature, concentration of the chemical, and exposure duration [30]. Haematological parameters of like RBC, HGB and HCT have been used as parameters of

physiological stress by toxic chemicals in fish [19,10,31,]. At 250 ppm and higher concentrations all the hematological parameters significantly reduced on exposure to H_2O_2 . This may be due to chemical oxidative stress to the treated fish [38,37]. Higher antioxidant enzyme gene expression after short exposure to sublethal concentrations of hydrogen peroxide have been reported in Atlantic Salmon [42]. Decrease of antioxidant enzymes due to H_2O_2 toxicity via intraperitoneal injection has been reported in *O. niloticus* by Jia *et al.*, (2019) [16]. The present study

reveals that, at a concentration of 150 ppm of H_2O_2 , the antioxidant enzyme status is increased, but at toxic levels, there is a marked reduction in the enzymes which may be due to decrease in production of these enzymes due to liver damage or due to excessive production of free radicals due to high stress, which are being scavenged by these enzymes. The damage in liver and gills may be due to the excessive production of free radicals *via* Fenton reaction as suggested by Ayadi *et al.*, (2015) [3].

Acute toxicity (LC₅₀—96 h) to formalin vary widely among fish species (0.1-640.0 mg/L) depending on various factors, as many fish species are sensitive to concentrations near those required for controlling and treating parasites [41]. According to certain protocols, formalin should be used in brief baths (lasting up to one hour) at concentrations between 150 and 250 ml/m³ or in long baths (lasting 24 hours) at concentrations between 10 and 15 ml/m³ [42,25,]. Increase in HGB, hematocrit and immature erythrocytes because of formalin exposure have been reported in carp C. carpio and rainbow trout Oncorhynchu- mykiss [36,45,47,17,]. In the present study various serum parameters of fish such as AST, ALT, CRE and BUN were increased significantly at and above 150 ppm of formalin compared to control and 50 ppm. Increased AST and ALT activity were seen in the blood and liver tissues of fish subjected to various doses of carbaryl, monocrotophos. deltamethrin, diazinon, and malathion for varying lengths of time [4,18,]. Decreased SOD activity may be a response of increased oxidative stress. The effect of Formalin on lipid peroxidation which results in the decrease in activity of antioxidant enzymes have been reported [35,43,46]. Rainbow trout treated to formalin at various doses showed significant decreases in CAT activity throughout their entire body hyperplasia of gill lamellae and fatty degeneration in the liver were observed in silver barb [11]. Kakuta et al., (1991) observed hypertrophy, hydropic degeneration and separation on the epithelial cells of gill lamella after exposed to 280 mg L-1 of formalin for 2 h. These histopathological changes in the gill tissue observed in the present study were qualitatively like those reported for formalin-treated rainbow trout and chinook salmon [44,36,44]. Mert et al., (2015) has observed secondary lamellar fusion after Formalin exposure along with hyperaemia of gill lamellae, telangiectasis on secondary lamellae bronchitis at a temperature in O niloticus. In the present experiment also, gills were found to be severely affected with shrinking, sloughing, and hyperaemia.

5. CONCLUSION

To reduce the use of antibiotics and other chemicals harmful for environment and consumers, there is a need to standardise protocols with FDA approved chemicals like H_2O_2 and formalin, to treat fish diseases and as preventive measures, which is cheap on a farmer's perspective and equally effective. However, the standardisation should be done for each species, because toxicity differs in different taxa and also with

the life stages. The result of the current study concluded that the therapeutic application of H_2O_2 and formalin with recommended dose 150 ppm and 50 ppm respectively is safe to treat adult *O. niloticus* for parasitic, fungal, and bacterial infections.

COMPETING INTERESTS

Authors have declared that no competing interests exist.

REFERENCES

- Arndt RE, Wagner EJ. The toxicity of hydrogen peroxide to rainbow trout Oncorhynchus mykiss and cutthroat trout Oncorhynchus clarki fry and fingerlings. Journal of the World Aquaculture Society. 1997;28(2):150-7.
- 2. Avendaño-Herrera R, Magariños B, Irgang R, Toranzo AE. Use of hydrogen peroxide against the fish pathogen Tenacibaculum maritimum and its effect on infected turbot (*Scophthalmus maximus*). Aquaculture. 2006;257(1-4):104-10.
- Ayadi I, Monteiro SM, Regaya I, Coimbra A, Fernandes F, Oliveira MM, Peixoto F, Mnif W. Biochemical and histological changes in the liver and gills of Nile tilapia Oreochromis niloticus exposed to Red 195 dye. RSC advances. 2015;5(106):87168-78.
- Banaee M, Sureda A, Mirvaghefi AR, Ahmadi K. Biochemical and histological changes in the liver tissue of rainbow trout (*Oncorhynchus mykiss*) exposed to sub-lethal concentrations of diazinon. Fish physiology and biochemistry. 2013;39:489-501.
- 5. Bartley DM. World Aquaculture 2020–A brief overview.
- Baticados MCL, Paclibare JO. The use of chemotherapeutic agents in aquaculture in the Philippines. In Diseases in Asian Aquaculture I. Proceedings of the First Symposium on Diseases in Asian Aquaculture, 26-29 November 1990, Bali, Indonesia (pp. 531-546). Asian Fisheries Society, Fish Health Section; 1992.
- Bowker JD, Carty D, Dotson MM. Efficacy of 35% PEROX-AID (hydrogen peroxide) in reducing an infestation of Gyrodactylus salmonis in freshwater-reared rainbow trout. North American Journal of Aquaculture. 2012;74(2):154-9.
- 8. Boyd C, McNevin A. Aquaculture, resource use, and the environment. John Wiley & Sons; 2015.
- Canton H. Food and agriculture organization of the United Nations—FAO. InThe Europa directory of international organizations. Routledge. 2021;2021;297-305.
- Chandrasekhar S, Jayabalan N. Haematological responses of the common carp, *Cyprinus carpio* L. exposed to the pesticide endosulfan.
- 11. Chinabut S, Limsuwan C, Tonguthai K, Pungkachonboon T. Toxic and sublethal effect

of formalin on freshwater fishes. Network of Aquaculture Centres in Asia-Pacific (NACA) WP8873, Bangkok-Thailand-NACA; 1988.

- 12. Clayton RR, Summerfelt RC. Toxicity of hydrogen peroxide to fingerling walleyes. Journal of Applied Aquaculture. 1996;6(3):39-49.
- 13. Fisheries FA. The state of world fisheries and aquaculture; 2006
- 14. Fisheries FA. The state of world fisheries and aquaculture; 2020.
- 15. Francis-Floyd R. Use of formalin to control fish parasites. University of Florida Cooperative Extension Service, Institute of Food and Agriculture Sciences, EDIS; 1996.
- Jia R, Gu Z, He Q, Du J, Cao L, Jeney G, Xu P, Yin G. Anti-oxidative, anti-inflammatory and hepatoprotective effects of Radix Bupleuri extract against oxidative damage in tilapia (*Oreochromis niloticus*) via Nrf2 and TLRs signaling pathway. Fish & shellfish immunology. 2019;93:395-405.
- Kakuta I, Namba K, Uematsu K, Murachi S. Physiological response of the fish, *Cyprinus carpio*, to formalin exposure--I. Effects of formalin on urine flow, heart rate, respiration. Comparative Biochemistry and physiology. C, Comparative Pharmacology and Toxicology. 1991;100(3):405-11.
- Karmakar S, Patra K, Jana S, Mandal DP, Bhattacharjee S. Exposure to environmentally relevant concentrations of malathion induces significant cellular, biochemical and histological alterations in *Labeo rohita*. Pesticide biochemistry and physiology. 2016;126: 49-57.
- Kawatsu H. Hematological characteristics of molinate anemia in common carp [*Cyprinus carpio*]. Bulletin of the Japanese Society of Scientific Fisheries (Japan). 1980;46(9).
- 20. Kiernan JA. Formaldehyde, formalin, paraformaldehyde and glutaraldehyde: What they are and what they do. Microscopy today. 2000;8(1):8-13.
- Kirici M, Yonar ME, Yonar SM. Response of antioxidant system to formalin in the whole body of rainbow trout, Oncorhynchus mykiss. Cellular and Molecular Biology. 2017;63(1):13-6.
- 22. Kumar V, Roy S. Aquaculture drugs: Sources, active ingredients, pharmaceutic preparations and methods of administration. J Aquac Res Dev. 2017;8(9):510.
- 23. Lieke T, Meinelt T, Hoseinifar SH, Pan B, Straus DL, Steinberg CE. Sustainable aquaculture requires environmental-friendly treatment strategies for fish diseases. Reviews in Aquaculture. 2020;12(2):943-65.
- 24. Lumsden JS, Ostland VE, Ferguson HW. Use of hydrogen peroxide to treat experimentally induced bacterial gill disease in rainbow trout. Journal of Aquatic Animal Health. 1998;10(3):230-40.

- Martins ML, De Souza VN, Moraes JR, De Moraes FR. Gill infection of *Leporinus* macrocephalus Garavello & Britski, 1988 (Osteichthyes: Anostomidae) by *Henneguya leporinicola* n. sp.(Myxozoa: Myxobolidae). Description, histopathology and treatment. Revista Brasileira de Biologia. 1999;59:527-34.
- 26. Mert R, Karasu Benli AÇ, Arslan G. Determination of histological and genotoxic effects of formalin on Nile tilapia (*Oreochromis niloticus* L.). Aquaculture research. 2015;46(11):2798-807.
- 27. No OT. 203: Fish, acute toxicity test. OECD guidelines for the testing of chemicals, Section. 1992;2:1-24.
- 28. Rach JJ, Howe GE, Schreier TM. Safety of formalin treatments on warm-and coolwater fish eggs. Aquaculture. 1997;149(3-4):183-91.
- 29. Rastiannasab A, Afsharmanesh S, Rahimi R, Sharifian I. Alternations in the liver enzymatic activity of Common carp, Cyprinus carpio in response to parasites, Dactylogyrus spp. and Gyrodactylus spp. Journal of Parasitic Diseases. 2016;40:1146-9.
- Russo R, Curtis EW, Yanong RP. Preliminary investigations of hydrogen peroxide treatment of selected ornamental fishes and efficacy against external bacteria and parasites in green swordtails. Journal of Aquatic Animal Health. 2007;19(2):121-7.
- Sampath K, James R, Velammal S. Effect of methyl parathion on blood parameters and its recovery in a catfish, Mystus keletius. Indian journal of fisheries. 2003;50(2):191-7.
- 32. Shao ZJ. Aquaculture pharmaceuticals and biologicals: Current perspectives and future possibilities. Advanced drug delivery reviews. 2001;50(3):229-43.
- 33. Shepherd CJ, Bromage NR, editors. Intensive Fish Farming; 1988.
- Singh M, Singh P. Drugs and chemicals applied in aquaculture industry: A review of commercial availability, recommended dosage and mode of application. J Entomol Zool Stud. 2018;6(6):903-7.
- 35. Skoet J, Stamoulis KG. The state of food insecurity in the world 2006: Eradicating world hunger-taking stock ten years after the world food summit. Food & Agriculture Org.; 2006.
- Smith CE, Piper RG. Pathological effects in formalin-treated rainbow trout (*Salmo gairdneri*). Journal of the Fisheries Board of Canada. 1972;29(3):328-9.
- Soivio A, Nikinmaa M. Swelling of erythrocytes in relation to the oxygen affinity of the blood of the rainbow trout, Salmo gairdneri Richardson. Stress and fish. 1981;1981.
- Soivio A, Oikari A. Haematological effects of stress on a teleost, *Esox lucius* L. Journal of fish biology. 1976;8(5):397-411.
- Speare DJ, Arsenault G, MacNair N, Powell MD. Branchial lesions associated with intermittent formalin bath treatment of Atlantic

salmon, *Salmo salar* L., and rainbow trout, Oncorhynchus mykiss (Walbaum). Journal of Fish Diseases. 1997;20(1):27-33.

- 40. Subasinghe R. Disease control in aquaculture and the responsible use of veterinary drugs and vaccines: The issues, prospects and challenges. Options Méditerranéennes. 2009;86:5-11.
- Tavares-Dias M. Toxicity, physiological, histopathological and antiparasitic effects of the formalin, a chemotherapeutic of fish aquaculture. Aquaculture Research. 2021;52(5):1803-23.
- 42. Thoney DA, Hargis Jr WJ. Monogenea (Platyhelminthes) as hazards for fish in confinement. Annual Review of Fish Diseases. 1991;1:133-53.
- 43. Vera LM, Migaud H. Hydrogen peroxide treatment in *Atlantic salmon* induces stress and detoxification response in a daily manner.

Chronobiology International. 2016;33(5):530-42.

- 44. Wedemeyer G, Yasutake WT. Stress of formalin treatment in juvenile spring chinook salmon (*Oncorhynchus tshawytscha*) and steelhead trout (*Salmo gairdneri*). Journal of the Fisheries Board of Canada; 1974.
- 45. Williams HA, Wootten R. Some effects of therapeutic levels of formalin and copper sulphate on blood parameters in rainbow trout. Aquaculture. 1981;24:341-53.
- X Xu BJ, Chang SK. A comparative study on phenolic profiles and antioxidant activities of legumes as affected by extraction solvents. Journal of food science. 2007;72(2):S159-66.
- Yamamoto KI. Effects of formalin on gas exchange in the gills of carp *Cyprinus carpio*. Comparative Biochemistry and Physiology Part C: Comparative Pharmacology. 1991;98(2-3):463-5.

© Copyright (2024): Author(s). The licensee is the journal publisher. This is an Open Access article distributed under the terms of the Creative Commons Attribution License (http://creativecommons.org/licenses/by/4.0), which permits unrestricted use, distribution, and reproduction in any medium, provided the original work is properly cited.

Peer-review history: The peer review history for this paper can be accessed here: https://www.sdiarticle5.com/review-history/116512